CASE STUDY 14



OF LUNG CANCER

Managing successful durvalumab consolidation after chemoradiation for locally advanced NSLC

Alessandro Di Federico, MD Italy

LEARNING GOALS

Goal 1: To identify the best treatment strategy according to patient's and tumor's characteristics.

Goal 2: To balance risks and benefits in the management of common immune-related adverse events that are frequently underestimated in terms of patient's tolerability.

Goal 3: To deal with the oftenambiguous imaging information during the radiographic follow up of patients that received chemoradiation therapy in the lungs followed by immunotherapy.

BACKGROUND

W.C. is a 76-year-old woman with a history of smoking (16.5 pack-years), without relevant comorbidities.

In February 2018, she was found to have a FDG avid lung nodule in the left upper lobe.

Bronchoscopy and mediastinoscopy were negative for malignancy.

She underwent a LUL wedge resection and mediastinal lymph node dissection in March at an outside institution, which should a stage II lung adenocarcinoma.

CASE STUDY 14



INITIAL TREATMENT

- paracetamol 1000 mg in case of pain.
- Zofran to control nausea and vomiting

COMORBIDITIES/MED HX

no relevant medical history

OVERALL DIAGNOSIS

Initial locally advanced lung adenocarcinoma, stage IIIB. PD-L1 TPS 0%.

LABS/IMAGING

- Lab tests unremarkable.
- Staging was complete
 with a brain MRI, which
 showed no metastatic
 brain disease,
- FDG-PET, confirmed the presence of mediastinal FDG avid lymph adenopathies.

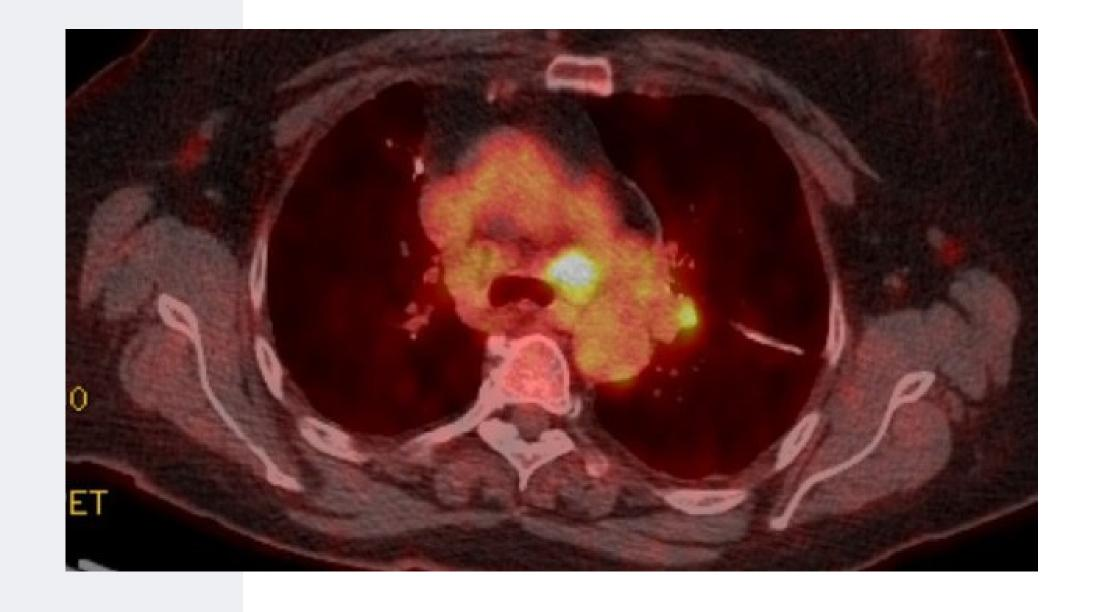

CASE STUDY 14



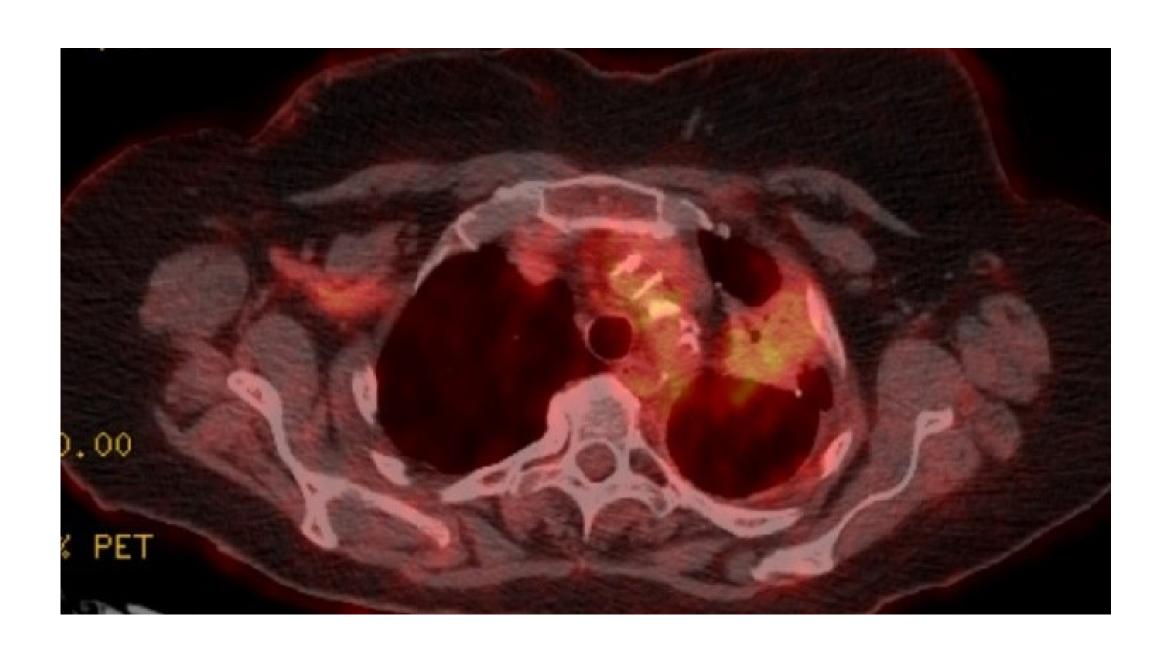

TREATMENT CONSIDERATIONS

• Considering the stage m the pathology and biology of the disease, and the ECOG PS of), the patient was a candidate to concurrent chemo-radiation therapy (6600 cGy) with cisplatin and pemetrexed, followed by durvalumab consolidation for 1 year.

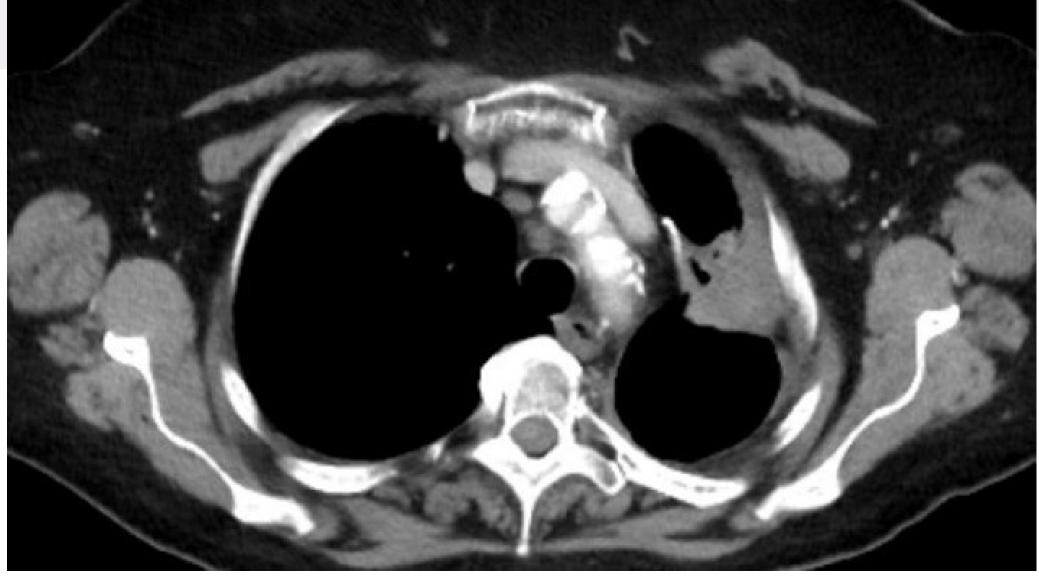

CASE STUDY 14



COMPLICATION CONSIDERATIONS

Want to learn more

Cholangitis

about this case?

VOTE FOR CASE 14



Scan showed an irregular soft tissue mass measuring 9.3 x 4.7 x 7.1 cm seen centered in the upper lobe abutting the mediastinal pleura, involving the left perihilar region and superior sequent of left lower lobe with multiple satellite nodules scattered in both lungs. Small left pleural effusion. There are also enlarged mediastinal, left hilar and left supraclavicular lymph nodes.